

Egyptian Journal of Animal Health

P-ISSN: 2735-4938 On Line-ISSN: 2735-4946 Journal homepage: https://ejah.journals.ekb.eg/

Impact of applying Albendazole and Levamisole against some intestinal parasites in fish By

Rehab E. M. Mowafy¹, Hend M. Megahed², Sarah A. A. Ibrahim³, Sanaa M. salim⁴, Abd-Allah S. Hamed⁵, Hala Salah⁶ and Soad Mekawy⁷

Pathology and Clinical Path. Dep.^(1,4,5&7) Fish disease Dep.⁽³⁾ and Biochemical Dep.^(2&6), Zagazig Provincial Lab. AHRI, ARC

Received in 10/7/2023 Received in revised from 30/7/2023 Accepted in 6/8/2023

.....

Keywords:

Proteocephalus sp Contraceacum sp Larvae Cestodes Orientocreadium sp Procamallanus sp Polyonchobothriumsp Clariasgarpeinus Oreochromis niloticus

ABSTRACT

The continuous search for more effective therapeutic strategies and drugs to overcome the fishs' intestinal parasites was an incentive to carry out this study in the context of drug resistance and because of parasitic diversity in both Oreochromis niloticus and Clarias garpeinus leading to economic problems. Two stages have been implemented to evaluate the therapeutic effect of the most used anthelmintic drugs albendazole, and levamisole. The survey of some fish farms for internal parasites was applied on 320 fish as a first stage. The parasitological examinations were applied on fish fecal matter including physical examination and clinical signs. pathological investigation in companion with parasitological one was executed on 50 positive fish obtained from positive cases previously examined. Sixty-six infected fish from first stage were transported to the second stage which is experimental by divided it into groups compared with non-infected fish. Full pathological, hematological and biochemical studies on experimental fish were executed. Our results of first stage were exhibited totally116 positive cases with prevalence (116/320) 36.25% of infestation with intestinal parasites. Five helminth parasites represented by cestode, nematode and trematode were isolated from total 50 dissected fish. The results of second stage were in favor of the treated groups showed marked improvement while both antiparasitic drugs revealed nearly similar results. Full pathological, hematological and biochemical studies were introduced.

INTRODUCTION

More than one and a half billion people worldwide depend on fish to supply 20% of the

total average animal protein intake. Fish farming is due to the increase in the need of animal protein in tropical areas (Areda, et al. 2019).

*Corresponding author: Rehab E. M. Mowafy, Zagazig Provincial Lab., Animal Health Research Institute, Agricultural Research Center, Giza, Egypt E-mail address: mowafyrehab@yahoo.com DOI: 10.21608/ejah.2023.311561 Egyptian expansion in fish aquaculture requires improvement in fish health management, (Al Malki , 2021). Knowledge of endemic fauna of helminths in fish is of great importance, parasites act as stressors to the health of their hosts, (Radwan et al. 2021). Parasitic infection in fish is prevalent all over the world and of particular importance in tropical areas (Soliman & Nasr, 2015). Parasitic infection in fish refers to disease conditions resulting from organisms living in the fish causing significant reduction in the production sector (Bassey, 2011). They make a decline in growth rate, weight loss, affect fish production, and increase fish mortalities (Chandra, 2006).

Fish is infected by different parasites and can act as intermediate hosts for many digenesis and cestodes, but they also can act as definitive hosts for many helminths. (Feist and Longshaw, 2008). The most common parasites of fish are gastrointestinal parasites that compete with the fish host for nutrients, hence reducing the essential nutrients to be absorbed by fish. Subsequently, these parasites decrease the growth of fish leading to morbidity and mortality and making the fish more susceptible to surrounding predators (Azadikhah et al. 2014 and Omeji et al. 2015).

Clarias gariepinus has been considered as an important fish for farming in Africa. C. gariepinus has many advantages such as, having a wide range of geographical distribution, high growth rate, not affected with handling and trauma, and well appreciated in many African countries (Akinsanya and Otubanjo, 2006). Nile tilapia (Oreochromis niloticus) is the most common fish currently being, cultured commercially (Abdel-Tawwab and El-Marakby, 2004). In intensive fish farming, managing and controlling helminthic infestation have a constant challenge, since these tasks are complicated by the limited availability of licensed anthelmintic drugs (Zuskova et al. 2018) with varying depresses of effectiveness. Anthelmintic drugs albendazole, and levamisole present a low toxicity (Hirazawa et al. 2013; Martins et al. 2001).

Histopathology is a key for identification the parasitic infection target organ and mode of

action at the organization (disease severity), which affect ecosystem function at the organization population level (Schwaiger, 2001).

Applying histopathological tools consider one of the greatest advantages in environmental screening, this category allows examining specific target organs including intestine, kidney and liver Furthermore, the pathological alterations found in these organs are normally easier to identify than functional ones (Fanta et al. 2003).

The objective of this study was to determine ameliorative efficacy of some anti-parasitic drugs control fish intestinal parasites and study prevalence rate of these parasites on *Oreochromis niloticus* and *Clarias gariepinus* fish with regarded to pathological, hematological and biochemical assessment.

MATERIAL and METHODS

First stage

The present study was carried out in July 2022 on some aquaculture. 320 lived fishs were examined through fecal content and physical examination for intestinal parasites from 8 fish farms located in Abbassa, Al-hosania and Faqoos cities being in Sharkia Governorate,160 fish from each species (20 Oreochromis niloticus / farm and 20 Clarias garipinus./ farm) were examined. Fifty infected fish from 320 were dissected and examined for parasitological examinations involved the skin, fins, gills, alimentary tract and body cavity of fish as a first stage. Samples were left for a few minutes into a petri dish containing saline solution, then opened and examined by light microscope. Trematodes and cestodes were preserved in 10% formalin for fixation, while nematodes were fixed by using ethyl alcohol (70%) directly after collection, (Marcogliese, 2001) and prepared for histopathological examination parasites were identified by lightmicroscope using the standard keys in the literature, (Bray et al. 2005) for trematodes, and (Bunkley & Williams, 1996; and Vernon, 2006) for cestodes and nematodes, respectively.

Fecal examination and egg count

Wisconsin sugar flotation fecal egg count technique

To perform this technique place five grams of feces into a plastic cup, then add 10 ml of Shteather's solution (made by adding 454 grams sugar to 355 ml of hot water and stirring until dissolved) then cool in the refrigerator) Mix the sample then place a funnel into a 15 ml centrifuge tube.

Centrifuge the test tube for 2-4 minutes, then fill the tube with the sugar solution, then place coverslip and let it for 5 minutes on a slide. Count all eggs using the 10x on the microscope. Once all of the eggs are counted, take the number and divided by 3 to determine the eggs per gram of feces (Bliss and Kvasnick, 1997)

Second stage

Experimental study :

Sixty six infected lived fish from both Oreochromis niloticus and Clarias garipinus were transported from first stage immediately into experimental tanks in (Aquaculture Diseases Research unit of Zagazig provincial lab, Animal Health Research Institute). Infected fish were divided into three groups / species compared with control group as following

- Gp.1 :Control non infected fish
- Gp.2 :Infected non treated
- Gp.3: Infected fish and treated with Albendazole
- Gp.4: Infected fish and treated with Levamisole

Samples either blood or tissues for different hematological, biochemical and histopathological examinations were collected after 72 hours from drug applying. Designated groups were: Full designated protocol of both stages was illustrated in figure (1)

Experimental drugs:

Levamisole (Levamisole hydrochloride) [®]: produced by (Sigma chemical company) bath 125 mg/L for 24 h.

Albendazole (Albendazole 2.5%)[®] produced

by Pharma Swede company and used in form of bath at dose of 500 mg/L for 24 h. Both Levamisole and Albendazole according to Dina Walstad, (2017)

Blood samples:

Two types of pooled blood samples were collected from each farm from caudal vein under complete a septic condition. The first blood sample was collected on EDTA for hematological examination (1ml). The second blood sample was taken without anticoagulant in a clean and dry centrifuge tube (3 ml), left to clot at room temperature and centrifuged at 3000 rpm for 5 min. Serum was collected, labeled, placed in dry clean-capped tubes and frozen at -20°C for biochemical analysis.

The hematological and biochemical study:

The erythrocytic count was carried out according to Feldman et al. (2000), hemoglobin concentration, packed cell volume and total leucocytic count were carried out according to Blaxhall and Daisley (1973). Differential leucocytic count were calculated according to (Cole, 1986). Superoxide dismutase (SOD) was assayed according to Kakkar et al. (1984). And total protein was assayed according to (Doumas et al. 1981) albumin (Drupt ,1974), Malondialdehyde (MDA) was assayed according to Satoh (1987) using chemical kits (Biomed Egypt). Also lyophilized Micrococcus lysodekticus used for serum lysozomal activity (Sigma M 3770).

Statistical analysis:

Statistical analysis was performed using the analysis of variance (ANOVA). Duncan's Multiple Range (Duncan, 1955) was used to determine differences among treatments mean at significance level of 0.05. All statistics were run on the computer using the SPSS program SPSS (2004).

Pathological examination

Specimens from infected fish in both stages from affected organs as liver, intestine, stomach in addition to skin and gills were collected from dissected *Oreochromis niloticus* and *Clarias garipinus* and fixed in 10% buffered neutral formalin. Paraffin sections 5 micron thick were prepared and stained with hematoxylin and eosin stain (Survama et al. 2013) and examined microscopically.

RESULTS

I-Parasitological Examination:

First stage

Out of total 320 fishs (160/species) were examined for intestinal parasites from 8 fish farms in Sharkia Governorate, 116 fish were positive for intestinal parasites with prevalence (36.25%). Prevalence of infestation in 8 farms in each species were illustrated in figure (1) Examination of 50 dissected fish were resulted in presence of some intestinal parasites in both fish species as follow:

In Oreochromis niloticus:

Out of 160 *Oreochromis niloticus* fish examined for helminth parasites (intestinal parasites) from 8 farms. 50 *Oreochromis niloticus* were infected by intestinal parasites with prevalence rate 31.25% from examined fish. Infestation with cestode (*Proteocephalus* sp larvae) in some farms (Figure A) and nematode (*Contraceacum* sp. Larvae) (Figure B) were demonstrated.

In Clarias gariepinus:

Out of 160 *Clarias gariepinus* fish from each farm, examined for helminth parasites (intestinal parasites) from 8 farms. Sixty-six *Clarias gariepinus* were infected by intestinal parasites with prevalence rate 41.25%. Infection with trematode (*Orientocreadium sp.*) (Figure C), cestode (Polyonchobothrium *sp*) (Figure D) and nematode (*Procamallanus sp.*) (Figure E) were demonstrated. Detailed results of prevalence rate of single and mixed infection in both *Oreochromis niloticus* and *Clarias gariepinus* were illustrated in table (1)

Eggs count mean for Cestode, Nematode and trematode in case of *Clarias gariepinus* only, all from 116 examined infected fish were calculated and tabled (table2).

II-Haematological analysis:

Results for hematological parameters represented in graph [(1a&1b) and (2a &2b)] showed that both oreochromis niloticus and Clarias gariepinus fish infected with parasites (group 2) revealed a significant decrease in the RBCs count, Hb concentration and packed cell volume; on the other hand, there was a significant increase in the WBCs when compared with control group (Group 1). Infected fish treated with anti-parasitic drugs (Group 3 and 4) showed a significant increase in RBCs count, Hb concentration and PCV% when compared with infected non-treated group. In the present study, lymphocytosis, oesinophilia, basophilia, were recorded in parasitic infected fish when compared with control group. Infected fish treated with anti-parasitic drugs (Group3 and 4) showed a significant decrease in WBCs, lymphocyte and eosinophil when compared with infected non-treated group.

III-Serum biochemical analysis:

Regarding to the biochemical parameters our results in graphs (1c & 2c) revealed that fish infected with parasites (Group 2) revealed a significant decrease (P < 0.05) in serum total protein, albumin and superoxide dismutase (SOD) when compared with control group (Group1). Infected fish treated with anti- parasitic drugs (Group 3 and 4) showed a significant increase in serum total protein, albumin and (SOD) when compared with infected nontreated Groups on the other hand infected nontreated Groups showed a significant increase in malondialdehyde activity and lysozyme activity comparing with control group and Infected fish treated with anti-parasitic drugs (Group 3 and 4) showed a significant decrease in malondialdehyde and lysozyme activity when compared with infected non-treated groups. There were no preferences for albendazole over levamizole and vice versa, as both had nearly similar ameliorative effects on the infestation

IV-Histopathological examination:

Clinical signs and macroscopical findings revealed general signs on infected Oreo-

chromis niloticus and Clarias gariepinus fish represented in emaciation, paleness of most of internal organs, distended gall bladder with bile and enlargement of abdominal cavities related to organs affection according to site of infestation while our microscopical lesions were numerous and affected mostly liver, stomach and intestine in both fish

Infestation with trematoda (Orientocreadium *sp*) larvae was demonstrated near intestinal serosa (Fig.4a) and in liver within fin capsule embedded in the hepatic parenchyma (Fig.4b) caused some lesions in examined organs of *Clarias gariepinus* only represented in shortening of intestinal villi (Fig.4a) and hydropic degeneration of hepatocytes (Fig.4c) while stomach showed congestion of submucosal blood vessels with submucosal edema and leucocytic cells infiltrations.

Infestation with Cestode (proteocephalus sp* and polyonchobothrium sp**) larvae in both Oreochromis niloticus, Clarias gariepinus consequently affected (intestine & liver)* and (stomach)** caused common microscopical lesions as mucinous degeneration of intestinal enterocytes (massive metaplasia of enterocytes to goblet cells) (Fig.4d) and submucosal oedema mainly in Clarias gariepinus infected with polyonchobothrium sp. while stomach which was the main affected organ suffered some lesions as gastric mucosal atrophy (Fig.4e), hyalinization of muscularis mucosa with congestion of submucosal blood vessels and leucocytic infiltration of mainly eosinophiles. Few hepatic lesions were recorded and represented in mild congestion and mild hepatic vacuolation. Oreochromis niloticus infected with proteocephalus sp. revealed intestine with submucosal edema, leuckocytic cells infiltration of mainly lymphocytes and macrophages while larvae could be seen inside hepatic parenchyma with granulomatous and fibroin's reaction (Fig.5a). Stomach showed submucosal fibrosis with mild diffuse congestion of submucosal blood vessels.

Infestation with Nematode (*contracaecum* sp* and polyonchobothrium sp**) larvae in both Oreochromis niloticus, Clarias gariepi-

nus consequently affected (intestine, stomach and liver)* and (stomach &intestine)** exhibited some lesions in the affected organs at the site infestation which were severe fibrosis of gastric muscularis mucosa with leucocytic cells infiltration of mainly eosinophils (Fig.5b). Gastric mucosal hypertrophy was also detected. Liver showed severe congestion of blood vessels with or without diffuse vacuolation of hepatocytes (Fig.5c). Remnant of larvae could be seen embedded in the hepatic tissue surrounded with fibrous inflammatory reaction (Fig.5d). Diffuse atrophy of hepatocytes could also observed. Fusion of intestinal villi with submucosal cellular infiltration. Clarias gariepinus infected with polyonchobothrium sp revealed almost similar lesions observed in stomach and intestine infected with contracaecum sp. and represented in intestinal submucosal edema, cellular infiltration and fusion of intestinal villi in addition to desquamation of other. Noticeable non infected common lesion in stomach of Clarias gariepinus was seen infected with procamallanus sp and represented in gastric mucosal hyperplasia with hyperatrophy of other mucosal parts

Experimental groups of both (Oreochromis niloticus *and Clarias gariepinus**) showed some changes related to treated groups, similar lesions and infection in group 2 (infected group) as those demonstrated in dissected fish of the first stage and exhibited liver infected with Orientocreadium sp. with diffuse vacuolation of hepatocytes. Intestine infected with proteocephalus sp. with submucosal edema and partial destruction of lamina propria (Fig.6a). Stomach infected with procamallanus sp. with gastric mucosal marked epithelial hyperplasia and hyperatrophy of other mucosal parts (Fig.6b). liver infected with contracaecum sp. With vacuolation of hepatocytes (Fig.6c). Liver of (gp.3) with diffuse disorganization of hepatic parenchyma and with periductal oedema (Fig.6d). Liver of (gp.4) with mild vacuolation of hepatocytes and normal architecture. Intestine of (gp.4) with apparently normal mucosa and submucosa. Some cases revealed liver with mild hyperplasia of hepatopancreatic epithelium. mild and moderate lesions were noticed markedly in treated groups compared with infected one.

DISCUSSION

In the present study multi-infestation in the same fish was recorded, *Proteocephalus sp.* was found in *Oreochromis niloticus* with prevalence rate 20%. Differ than that detected by **Onoja-Abutu, et al. (2021)** who reported prevalence rate 6.2%. and with almost near to that percent detected by **Outa et al. (2021)** who found Proteocephalus sp. in *Oreochromis niloticus* with prevalence rate 27.3%.

In the present study, one nematode *Contraceacum* sp. Larvae in *Oreochromis niloticus* with prevalence rate 56%. The genera of nematode identified in the body of *Oreochromis niloticus* were *Contracaecum* the most prevalent (54.4%), **Abiyu, et al. (2020).** The prevalence of *Contracaecum* of Nile Tilapia (*Oreochromis niloticus*) in Selected Fish farms, in Amhara Regional State was 58.8%, **Adugna, (2020)** near to our detected prevalence rate.

In the present study, *Orientocreadium* sp. found infected in *Clarias gariepinus* with prevalence rate 27.3%. The infestation by *Orientocreadium batrachoides* showed high prevalence in *Clarias gariepinus* (63.15%), **Taha**, (2018). Total of 144 *Clarias gariepinus* samples were collected from fish markets at Qena province for parasitological examinations, they infected by *Orientocreadium batrachoides* with prevalence rate (24.3%), **El-Seify, et al. (2017).**

In the present study, *Polyonchobothrium* sp found infected in *Clarias gariepinus* with prevalence rate (13.6%). Total of 144 *Clarias gariepinus* were collected from fish markets at Qena Governorate *Polyonchobothrium clarias* with prevalence rate (5.6%), **El-Seify, et al.** (2017). The helminth parasites investigation from Qalubia governorate in *Clarias gariepinus, Polyonchobothrium clarias* was found infected with prevalence rate (6.67%), **Ali, et al.** (2020).

In the present study, *Procamallanus* sp found infected in *Clarias gariepinus* with prevalence rate (31.8%). The investigation of hel-

minth parasites from Qalubia governorate in *Clarias gariepinus, Procamallanus laeviconchus* was found infected with prevalence rate (33.3%), **Ali, et al. (2020).** Total of 144 *Clarias gariepinus* were collected from fish markets at Qena Governorate *Procamallanus laeviconchus* with prevalence rate (5.6%), **El-Seify, et al. (2017).** High prevalence of some parasites could be attributed to presence of mixed infestation that registered in both species

Hematological parameters:

Results of RBCS count, Hb concentration and PCV% showed significant decrease these results agree with Martins et al. (2004) Kundu et al. (2016) these changes may be due to the fact that parasitic infestation leads to anemia, and parasites itself act as a stress factor, more over changes in PCV attributed to release of catecholamine, which can mobilize RBCs from spleen or cause fluid shift into the intracellular compartment leading to red blood cell swelling ,Similar results were recorded by Sabri et al. (2009) & Nabuchi et al (2015). More over Lofty et al (2003) attributed the reduction of RBC, PCV and Hb to chronic liver inflammation which causes depression of erythrogenesis leading to severe anemia. In the present study significant increase in WBC count was found in parasitized fish that due to the fact that WBCs play a major role during infestation by stimulating the immune system and haemopoietic tissues to produce antibodies and chemical substances which have defense mechanism against infection (Khurshid & Ahmad, 2012).

In our study a significant increase in heterophils and eosinophil these results agree with **Wakenell, (2010)** mentioned that heterophils infiltration increase immediately after infestation as a first defense mechanism followed by increase in eosinophil concentration as a response to parasitic infestation, more over **Rosenberg et al. (2007)** reported that During parasitic infestation, the numbers of peripheral blood eosinophils are highly increased under the influence of T helper -2 cell-derived IL-5 and IL-3, and eosinophils are recruited from the circulation into inflamed or damaged tissues by the eosinophil selective chemokine. Treatment of infected fish with anti-parasitic drugs resulted in improvement in hematological parameters, our results in accordance with **Speare et al. (1999)** who reported that albendazole was effective against *loma salmonae*, also **Alves et al. (2019)** reported that levamisole was 100% effective as therapeutic baths in parasitic infected fish.

Serum biochemical analysis:

In this study, a decrease in the serum protein and albumin values of the parasitized fish, these findings agree with Celik & Aydın, (2006) whom reported a decrease in total protein value as a result of long fasting and vari-Additionally, Bhakous distress factors. thavathsalam and Srinivasa, (1984) stated that parasitic infestation causes proteolysis of serum protein, which results in the liberation of free amino acids and necrosis of hepatocytes, additionally this decline may be attributed to the increased level of transaminase activity, indicating the rapid utilization of reserve foods like protein and carbohydrate under stress conditions. Another point of view Eissa et al., (2010) stated that the decrease in total protein can be attributed to the consumption of the nutrient materials by parasites and inhibition of protein and nutrient absorption in the nutrient materials

Antioxidants are very useful in the evaluation of health status and have been widely used as biomarkers of oxidative stress in fish that were exposed to xenobiotics in experimental conditions or inhabited polluted environment (Rudneva et al. 2012; Kaptaher et al. 2014).

Parasite invasion is act as stress factor on organism and may stimulate reactive oxygen species (ROS) production. In the present study the parasitized fish showed a significant increase in malondialdehyde activity and a significant decrease in the level of SOD, our results in agree with [Mikraykov & Silkina, (2006) and Skuratovskaya & Zav'yalov, (2006))] whom reported a decrease in total antioxidant activity and increase of lipid peroxidation . Our results disagree with Skuratovskaya and Zav'yalov, (2018) who reported an elevation in the level of antioxidant enzyme in parasitized black Sea whiting Merlangius, that explained by that the response of antioxidant system in parasitized fish is not uniform and it depends on parasite species, tested tissues and specificity of enzyme (Hursky and Pietrock, 2015).

Fish lysozyme is an exceptionally widespread defense molecule of the innate immune system, which is important for protection against fish pathogen (Saurabh and Sahoo, 2008). In the present study the parasitized non treated fish evoked a significant increase in lysozyme activity, our results agree with Rashed et al. (2021) reported that in parasitic infestation the level of lysozyme increase to overcome the stress conditions associated with infestation, our results disagree with Khalil et al. (2018) and Karagouni et al. (2005) who reported a decline in lysozyme activity in parasitized fish.

Histopathological examination with macroscopical alterations in examined organs of *Oreochromis niloticus* were in partial accordance with the observations of **Mathenge**, (2010) and with far similar to those in examined organs of *Clarias gariepinus* detected by **Radwan et al. (2021).** Tissue damage in the infected organs could be attributed to the direct effect of localized parasites causing spontaneous irritation in the site of infestation as in digenetic trematodes (Noga, 2010).

Presence of larvae as a foreign antigen inside the host tissues as in *Orientocreadium* in the intestinal tissue and hepatic parenchyma provoke its immune system to trigger the inflammatory elements as a defense against , hence inflammatory reaction occur including vascular congestion , tissue edema and cellular infiltration. Intestinal parasites provoke structural modification of host tissue and induce alterations in normal intestinal physiology as impairment in process of digestion and absorption of food, water and electrolytes (**Hoste, 2001**) which explained the mucinous degeneration and excessive mucous secretion into lumen.

Our observed lesions in infected liver, intestine and stomach in both digenetic trematodes (Orientocreadim sp) and cestode (Polyonchobotrium sp) were in partial accordance with those obtained by (Walaa et al. 2012) and with (Eissa et al. 2012) who observed similar lesions in liver, intestine and stomach of Clarias gariepinus infected with cestode (Polyonchobotrium sp).

The alterations observed in histopathology of the vital organs of fish *due* to experimental Procamallanus infestation appear to be induced by excretory and secretory metabolites (exotoxins/endotoxins) produced by the parasites harbouring the intestine. (Shashi Ruhela et al. 2012) while lesions observed in (Clarias spp. and Heterotis niloticus) infected with proteocephalus sp by Wabuke -Bunoti, (1980) were in trend with our results, the author mentioned that these worms pose a potential risk to these native fish species and reported some tissue response (inflammation) around bothria of P. clarias attached to gut mucosa in infected Lake Victoria C. gariepinus. In the same fish, however, bothridial penetration into the gall bladder mucosa causes pronounced nodules. Such nodules contained granulomatous and fibrous tissue. Reduction of lesions intensity in farms applied prophylactic regimens could be attributed to the drug action on helminth larvae in reduction of heavy infestation in both larval number and its migration inside fish organs.

CONCLUSSION:

Parasitic diversity of intestinal infestation in both *Clarias garpeinus* and *Oreochromis niloticus* with considerable prevalence rate in summer season were recorded. The effectiveness of applying both commonly used anti parasitic drugs (Albendazole and levamizole) in control of intestinal helminth in fish.

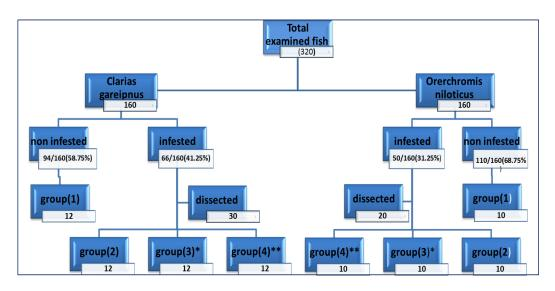

Figure (1) Diagram for protocol design of the whole study.(*) Albendazole treated group(**) Levamizole treated group

Table 1. Prevalence rate of single and mixed infestation in both Oreochromis niloticus and Clarias gariepinus:

Oreochromis niloticus			Clarias gariepinus						
Single Infection		Mixed Infection	Single Infection			Mixed Infection			
Proteocephalus	Contra- ceacum	Proteo. + Contra.	Ori- entocr- eadium	Polyon- cho- bothrum	Pro- camal- lanus	Orien. + Poly.	Orien. + Proc.	Poly. + Pro.	Orien. + Ploy. + Pro.
10 (20%)	28 (56%)	36 (72%)	18 (27.3%)	9 (13.6%)	21 (31.8%)	26 (39.3%)	14 (21.2%)	4 (6%)	17 (25.7%)

Table 2. Egg count mean (first stage) from 116 examined infected fishe in 8 farms

	Fish Clarias gariepinu	Oreochromis niloticus
parasite		
Cestode	48	29
Nematode	86	43
Trematode	22	0

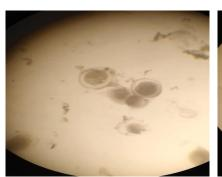

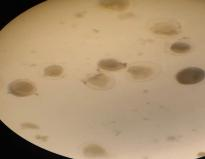

Nematode eggs (X 100)

B) cestode eggs (X 100)



Larval stage of Polyonchobothrium with early stage scolex (X 100)

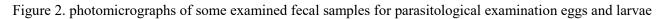



A) Proteocephalus sp a-*Proteocephalus* sp: Phylum: Platyhelminthes Class: Cestoda Order: Proteocephalidea Family: Proteocephalidae Genus: Proteocephalus sp. Larvae Site of infestation: Intestine

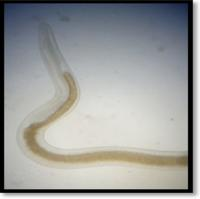

B) Contraceacum sp. Larvae b- Contraceacum sp. Larvae: Phylum: Nematoda Class: Chromadorea Order: Rhabditida Family: Anisakidae Genus: Contraceacum sp. Site of infestation: Intestine & Body cavity

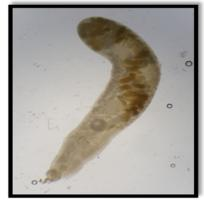

(C) Orientocreadium sp Phylum: Platyhelminthes Class: Trematoda Order: Digenea Family: Orientocreadium Genus: Orientocreadium sp Site of infestation: Intestine

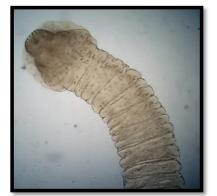

(D) Polyonchobothrium sp. Phylum: Platyhelminthes Class: Cestoda Order: Pseudophyllidea Family: Bothriocephalidae Genus: Polyonchobothrium sp Site of infestation: Stomach

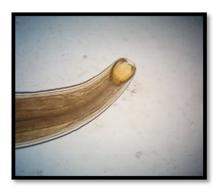

E) Procamallanus sp. Phylum: Platyhelminthes Class: Nematoda Order: Spiruridea Family: Camallanidae Genus: Procamallanus sp Site of infestation: : Intestine

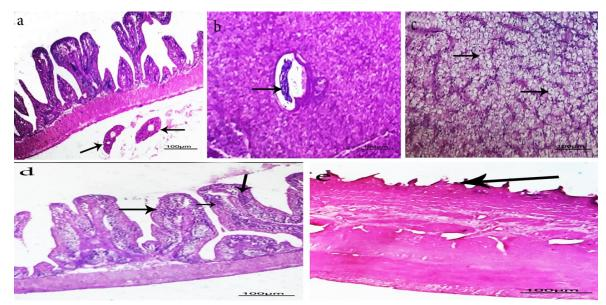

Figure (4) Photomicrograph of H&E stained section of infected *Clarias gariepinus** and *Oreochromis niloticus* ** a)* intestine infected with *Orientocreadium sp.* showing larvae near intestinal serosa (arrows) with shortening of intestinal villi (arrowhead). b)* liver infected with *Orientocreadium sp.* showing larvae within fin capsule embedded in the hepatic parenchyma (arrow) c)* liver infected with *Orientocreadium sp.* Showing diffuse vacuolation of hepatocytes (arrow) d)* intestine infected with *polyonchobothrium sp.* showing mucinous degeneration of intestinal enterocytes (arrows) e)* stomach infected with *polyonchobothrium sp.* with gastric mucosal atrophy (arrow) (scale bar=100 µm)

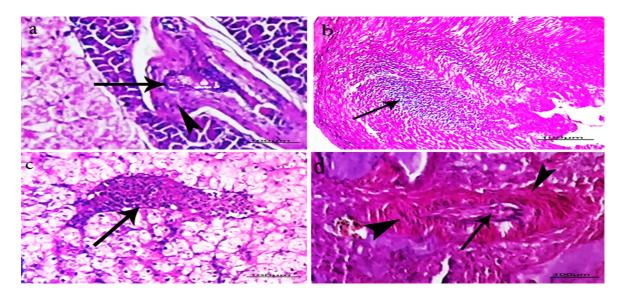

Figure (5) Photomicrograph of H&E stained section of infected *Oreochromis niloticus* * and *Clarias gariepinus*** a) live with *proteocephalus sp* showing granulomatous reaction (arrowhead) surrounded the larvae infected hepatic parenchyma (arrow) with granulomatous and fibronous reaction (arrow head) b) * stomach infected with *contracaecum sp.* showing severe fibrosis of galaris mucosa (arrow) c)* liver infected with *contracaecum sp.* showing severe congestion of blood vessels (arrow) with diffuse van hepatocytes d)* liver infected with *contracaecum sp.* Showing presence of remnant of larvae (arrow) embedded in hepatic parenchi ated with fibrous inflammatory reaction (arrows head) (scale bar =100 µm)

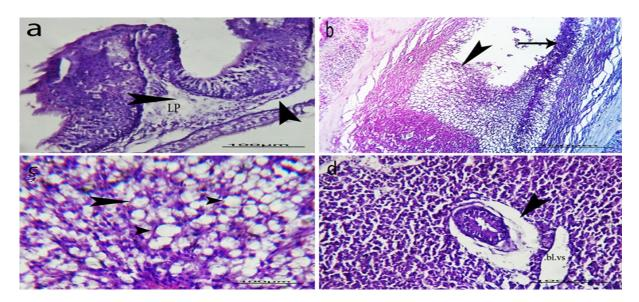

Figure (6) Photomicrograph of H&E stained section of experimental groups of both *Oreochromis niloticus* *and *Clarias gariepinus*** .a)* intestine of (gp.2) infected with *proteocephalus sp* .showing submucosal edema (arrowshead) with partial destruction of lamina propria . b) ** stomach of (gp.2) infected with *procamallanus sp*. showing variable degrees of epithelial hyperplasia (arrowhead) with hyperatrophy of other mucosal parts (arrow) .c)* liver of (gp.2) infected with *contracaecum sp*. showing diffuse vacuolation of hepatocytes (arrows head) . d)** liver of (gp.3) showing mild periductal edema (arrow head). (scale bar =100 μ m)

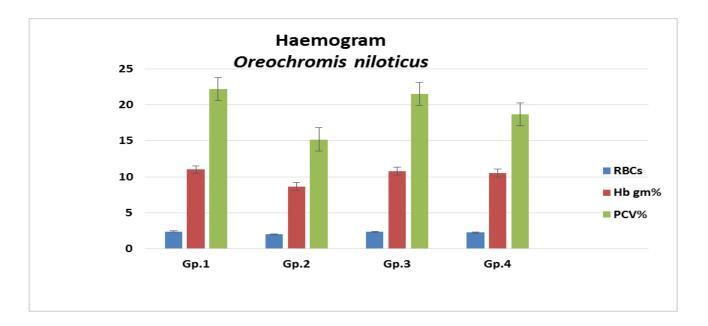

Graph (1a) Mean values of hemogram parameters in Oreochromis niloticus fish after treatment (first stage):

significantly different at P < 0.05 with error bars

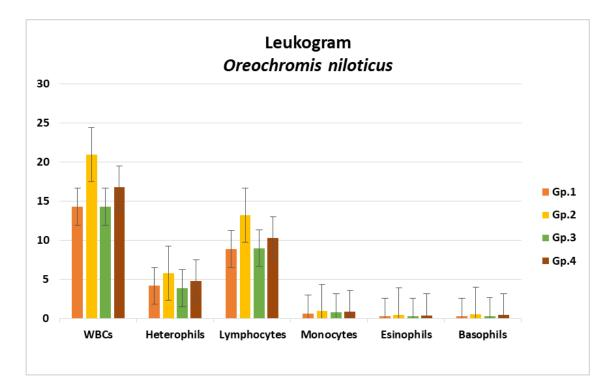

Graph (1b): Mean values of leukogram parameters in *Oreochromis niloticus* fish after treatment (first stage): significantly different at P < 0.05 with error bars

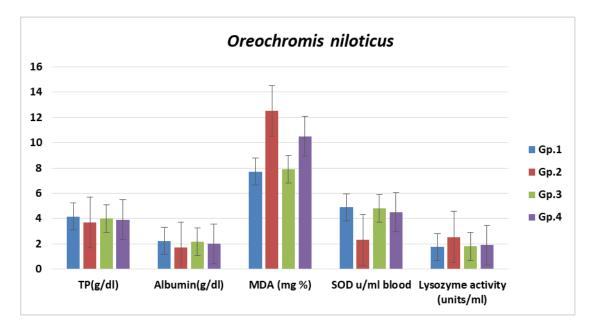

Graph (1c) : Mean values of biochemical parameters in *Oreochromis niloticus* fish after treatment (first stage): significantly different at P < 0.05 with error bars

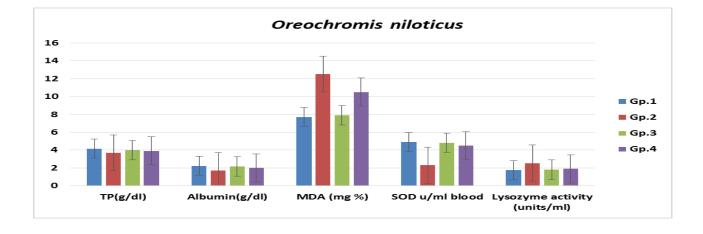

significantly different at P < 0.05 with error bars

Graph (2a) : Mean values of hemogram parameters in *Clarias gariepinus* fish after treatment (second stage)

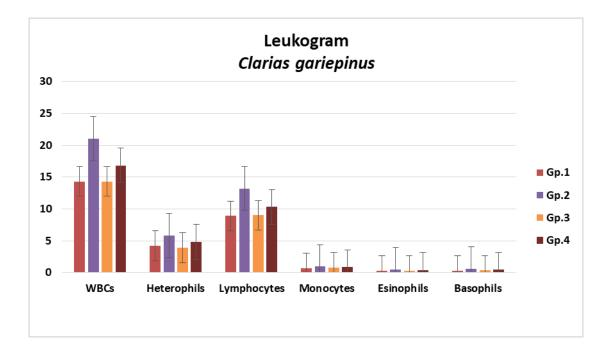

Graph (2b): Mean values of leukogram parameters in *clarias gariepnus* fish after treatment (second stage):

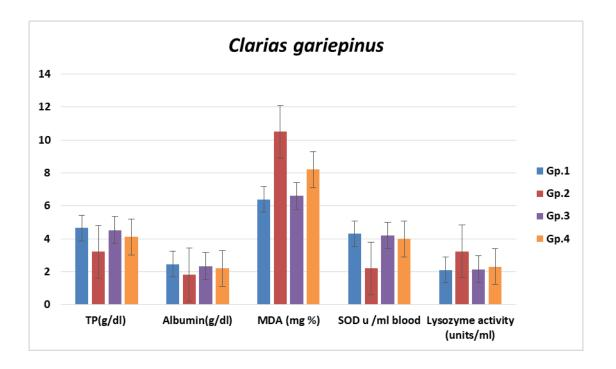

Graph (2c) : Mean values of biochemical parameters in *Clarias gariepinus* fish after treatment (second stage) Significantly different at P < 0.05 with error bars

REFERENCES

- Abdel-Tawwab M, El-Marakby HI. 2004. Length–weight relationship, natural food and feeding selectivity of Nile tilapia; Oreochromis niloticus (L.) in fertilized earthen ponds. The 6th International Symposium of Tilapia in Aquaculture ISTA Manila, Philippines.
- Abiyu M, Mekonnen G, Hailay K. 2020. Prevalence of Internal Nematode Parasites of Nile Tilapia. Oreochromis niloticus, Journal of Aquaculture Research & Development, Vol. 11 Iss. 2 No: 582.
- Adugna M. 2020. The Prevalence of Fish Parasites of Nile Tilapia (Oreochromis niloticus) in Selected Fish farms, Amhara Regional State. Ethiopian Journal of Agricultural Sciences, 30(3):119-128.
- Akinsanya B, Otubanjo OA. 2006. Helminth Parasites of Clarias gariepinus (Clariidae) in Lekki Lagoon, Lagos, Rev. Biol. Trop., (54): 93-99.
- Al Malki S. 2021. Drastic parasitic infesta-

tions among cultured tilapias at El-Abbassa fish farms, Egypt, with respect to stressors of abiotic factors. Journal of Aquatic Biology and Fisheries, 25(3): 281 -295.

- Ali M, Lotfy A, Nigm A. 2020. Two gastrointestinal parasites from freshwater sharptooth catfish, Clarias gariepinus (Burchell, 1822). Egyptian Journal of Aquatic Biology and Fisheries, 24(4): 463-478.
- Alves CMG, Nogueira JN, Barriga IB, dos Santos JR, Santos GG, Tavares Dias M. 2019. Albendazole, levamisole and ivermectin are effective against monogeneans of Colossoma macropomum (Pisces: Serrasalmidae). J Fish Dis.405-412(42):2019
- Areda TA, Mitiku MA, Woldearegay YH, Teklu A, Getachew S. 2019. Prevalence of major parasites of Nile tilapia (Oreochromis niloticus) in south west Showa zone selected fish farms, Oromia region, Ethiopia. International Journal of Fisheries and Aquatic Studies, 7(3): 165-

170.

- Azadikhah D, Nekuie Fard A, Seidgar M, Amin H. 2014. The infestation rate and pathologic lesions induced by Proteocephalus osculates (Goeze, 1782) in European catfish (Silurus glanis) from North-west of Iran. Bull. Env. Pharmacol, Life Sci. 3 (V): 63-68.
- Bassey SE. 2011. A Concise Dictionary of Parasitology (Eds). Zetus Concepts, Port Harcourt, (3):115.
- Bhakthavathsalam R, Srinivasa Reddy Y. 1984. Importance of protein metabolism during acute exposure of Anabas testudineus to lindane. Environ. Ecol 1984; (2): 194-8.
- Blaxhall PC, Daisley KW. 1973. Routine haematological methods for use with fish blood. Journal of Fish Biology, (5):771-781
- Bliss DH, Kvasnick WG. 1997. The fecal examination in food animal practice, the compendium; 104-109.
- Bray RA, Gibson DI, Jones A. 2005. CAB International and the Natural History Museum, Keys to the trematoda, Vol 2.
- Bunkley WL. Williams EH.1996. parasites of off shore big Game fishs of Puerto Rico and the Western Atlantic, includes bibilografical references pag 334-362
- Çelik EŞ, Aydın S. 2006. Effect of Trachelobdella lubrica (Hirudinea: Piscicolidae) on biochemical and haematological characteristics of black scorpion fish (Scorpaena porcus, Linnaeus 1758). Fish Physiol. Biochem., (32): 255-280.
- Chandra KJ. 2006. Fish parasitological studies in Bangladesh: a review. Journal of Agriculture & Rural Development, 4(1): 9-18.
- Cole EH. 1986. Vet. Clinical Pathology. 4th Ed. W.B. Sanon infectedders Company Philadelphia, London, Toronto, Mexico City, Rio de janeiro, Sydney, Tokyo, Hongkong.
- Doumas B, Carter R, Peers T, Schaf- fer R. 1981. Method for determination of total protein in serum. Clin. Chem. 27. 1642.

- Drupt F. 1974. Colorimetric method for de termination of albumin. Phar. Bio. (9).
- Duncan DB. 1955. Multiple range and multiple "F" test. Biometrics, 11:10.
- Eissa IAM, Ramadan AF, Mohamed Y, Abdelmola HI. 2010. Entero-parasitic infestation and the associated pathological lesions in Clarias gariepinus at Ismailia province. J. Agric. Vet., 3(1): 21-32.
- Eissa IAM, Zaki VH, Ali NGM, Zaki MS. 2012. Studies on prevailing cestodiasis in wild African catfish Clarias gariepinus at Kafr El-Sheikh Governorate. Life Sci. J., 9 (3):506-511.
- El-Seify MA, El-Dakhly KM, Metwally A, Mohammed ES, Fawaz MM. 2017. Prevalence of gastrointestinal parasites infecting fish (clarias gariepinus) in qena governorate. kafrelsheikh veterinary medical journal, 15(1): 65-88.
- Fanta E, Rios FSA, Romão S, Vianna ACC, S, Freiberger 2003. Histopathology of the fish Corydoras paleatus contaminated with sublethal levels of organophosphorus in water and food. Ecotoxicology and environmental safety, vol.(54):119-130.
- Feist SW, Longshaw M. 2008. Histopathology of fish parasite infestation - importance for populations. J. Fish Biol., (73): 2143-2160.
- Feldmann BV, Zinki JG, Jain NC 2000. Shalm's Veterinary Hematology. 5th ed. Lea and Fibiger, Philadelphia, USA.
- Hirazawa N, Akiyama K, Umeda N. 2013. Differences in sensitivity to the anthelmintic praziquantel by the skin-parasitic monogeneans Benedenia seriolae and Neobenedenia girellae. Aquaculture, 404:405 59-64
- Hoste H. 2001. Adaptive physiological processes in the host during gastro intestinal parasitism. Int. J. Parasitol, vol. (31): 231-244.
- Hursky O, Pietrock M. 2015. Intestinal nematodes affect selenium bioaccumulation, stress biomarkers, and health parameters in juvenile rainbow trout (Oncorhychus

mykiss. Environmental Science & Technology 49(4): 2469-2476

- Kakkar P, Das B, Visvanathan PN. 1984. A modified spectrometric assayof superoxide demutase. Ind. J. Biochem.Biophys., (211): 131-132.
- Kaptaher B, Kankaya E, Dogan Y, Celik, I. 2014. Histopathology and oxidative stress in the liver of Chalcalburnus tarichi living in lake Van, Turkey. Life Science Journal 1(8): 66-76.
- Karagouni E, Athanassopoulou F, Tsagozis P, Ralli E, Moustakareas T, Lytra K, Dotsika E. 2005. The impact of a successful antimyxosporean treatment on the phagocyte functions of juvenile and adult Sparus aurata L. International Journal of Immnon infectedopathology and Pharmacology, 18 (1):121-132.
- Khalil R, Medhat SS, Hanan AG, Khallaf M, Sherif ES. 2018. Seasonal Parasitic Infestations and their Close Relationship to Immune Suppression in Cultured Sea Bass (Dicentrarchus labrax 1) and Sea Bream (Sparus auratus). Biomed J Sci&Tech Res 6(4).
- Khurshid I, Ahmad F. 2012. Impact of helminth parasitism on haematological profile of fishs of Shallabugh Wetland, Kashmir. Trends in Fisheries Res., 1(1): 10-13.
- Kundu I, Kumar P, Mandal DR, Gürelli G. 2016. Study of Pathophysiological Effects of the Nematode Parasite Eustrongylides sp. on Freshwater Fish Channa punctatus by hematology, Serum Biochemical, and histological Studies Turkiye Parazitol Derg (40): 42-7.
- Lofty HS, Mahmoud SM, Abdel-Gawad MA. 2003. Some studies on Fascioliasis in Mid-Egypt. AGp.icultural Research 2003; 81 (2):209-227.
- Marcogliese DJ. 2001. Parasites of fish in freshwater; 3rd edition, 151-164.
- Onoja-Abutu AE, Okpanachi MA, Yaro CA, Nasif O, Alharbi SA, Batiha GES. 2021. Branchial Chamber and Gastrointestinal

Tracts Parasites of Fish Species in Rivers Niger and Benue at Lokoja, North Central, Nigeria. International Journal of Zoology 39(1), 34-52.

- Martins ML, Tavares-Dias M, Fujimoto RY, Onaka EM, Nomura DT. 2004. Haematological alterations of Leporinus macrocephalus)Osteichtyes: Anostomidae) naturally infected by Goezia leporine) Nematoda: Anisakidae) in fish pond. Arq Bras Med Vet Zootec; (56): 640-6.
- Martins ML, Onaka EM, Moraes FR, Fujimoto RY. 2001. Mebendazole treatment against Anacanthorus penilabiatus (monogenea, Dactylogyridae) gillparasite of cultivated Piaractus mesopotamicus) Osteichthyes, Characidae) in Brazil. efficacy and Phematology. Acta Parasitologica, (46): 332–336.
- Mathenge CG. 2010. Prevalence, intensity and lesions associated with helminth infection in farmed and wild fish in upper tana river basin,Kenya.. A thesis for M.D. in fish science, faculty of veterinary medicine, university of Nairobi
- Mikraykov VR, Silkina NI. 2006. Characteristics of lipid peroxidation in the system host -parasite at the case Ligula intenstinalis L. (cestoda, Pseudophyllidae) – Abramis brama (L.). Biologyof indoor waters (4): 63-66.
- Nnabuchi O, Ejikeme OG, Nwani CD, Ochang S, Somdare P, Amarachi AC. 2015. Effect of parasites on the biochemical and haematological indices of some clariid (Siluriformes) catfishs from Anambra River, Nigeria. Int. J. Fish. Aquat. Studies; 3 (2): 331-336.
- Noga EJ. 2010. Fish disease: diagnosis and treatment. Veterinary parasitology, vol. (140):90-97.
- Omeji S, Obande RA, Member ST. 2015. Prevalence of endoparasites of Synodontis shcall and Synodontis ocellifer (Upside-Down Catfish) from Lower River Benue, Nigeria. Int. J. Anim. Biol., 1(5): 176-181.

- Onoja-Abutu AE, Okpanachi MA, Yaro CA, Nasif O, Alharbi, SA, Batiha, GES. 2021. Branchial Chamber and Gastrointestinal Tracts Parasites of Fish Species in Rivers Niger and Benue at Lokoja, North Central, Nigeria.
- Outa JO, Dos Santos QM, Avenant-Oldewage A, Jirsa F. 2021. Parasite diversity of introduced fish Lates niloticus, Oreochromis niloticus and endemic Haplochromis spp. of Lake Victoria, Kenya. Parasitology Research, 120(5): 1583-1592.
- Radwan M, Shehata S, Abdelhadi Y, Mohammed, R, Mohamed, M, Magdy M. 2021.
 Histopathological Egyptian, Haematological and Biochemical Indices of Clarias gariepinus (Burchell, 1822) Parasitized by Endoparasitic Fanon infecteda in Fish Farm of the Northeastern Egypt. Turkish Journal of Fisheries and Aquatic Sciences, 21(9): 465-478.
- Radwan1 M, Shehata1 S, Abdelhadi Y, Mohammed R, Mohamed M, Magdy M. 2021.
 Histopathological, Haematological and Biochemical Indices of Clarias gariepinus (Burchell, 1822) Parasitized by Endoparasitic Fanon infecteda in Fish Farm of the Northeastern Egypt Turk. J. Fish. & Aquat. Sci. 21(9): 465-478
- Rashed MA, Sabreen EF, Asmaa ME. 2021. Effect of isopoda on the health status of gilthead seabream (Sparus aurata). Egyptian Journal of Animal Health 1, 1 (2021):34-43
- Rosenberg HF, Phipps S, Foster PS. 2007. Eosinophil trafficking in allergy and asthma. J Allergy Clin Immnon infectedol 2007; (119): 1303-1310.
- Rudneva II, Skuratovskaya EN, Dorohova II, Kovyrshina TB. 2012. Use of fish blood biomarkers for evaluation of marine environment health. World Journal of Science and Technology 2(7): 19–25.
- Sabri DM, Mohamed AE, Ismail AE, Hafiz MK. 2009. Impact of henneguyosis infestation on Hematological parameters of catfish (clarias gariepienus), Int. J. AGp.ic.

Biol., (2): 228-230.

- Satoh K. 1987. Lipid peroxide) (Malondialdehyde) colorimetric Methods. Clin. Chem. Acta, (90):37.
- Saurabh S, Sahoo PK. 2008. Lysozyme: an important defense molecule of fish innate immune system. Aquaculture Research, 39 (3): 223–239.
- Schwaiger J. 2001. Histopathological alterations and parasite infection in fish: indicators of multiple stress factors. Journal of Aquatic Ecosystem stress and recovery vol. (8), page 231- 240 (2001)
- Shashi Ruhela AK, Pandey AK, Khare 2012. Haematological, biochemical and histopathological in clarias batrachus (linn) induced by experimental procamallanus infection Biochem. Cell. Arch. Vol. 12, No. 1, pp. 189-204.
- Skuratovskaya EN, Zav'yalov AV. 2006. The influence of parasite invasion on several antioxidant enzyme activities in the tissues of Black Sea sprat (Sprattus sprattus phalericus R.). Fisheries in Ukraine (46-47): 54-55.
- Skuratovskaya EN, Zav'yalov AV. 2018. Health parameters and antioxidant response in Black Sea whiting Merlangius merlangus parasitized by nematode Hysterothylacium aduncum. Comnon infectedicata Scientiae 9(4): 700-709.
- Soliman NF, Nasr SM. 2015. Metal contents in common edible fish species and evaluation of potential health risks to consumers. Technical Paper 31, FAO, Rome. Journal of Coastal Life Medicine, (3): 956-961.
- Speare D, Athanassopoulou F, Daley J, Sánchez JG. 1999. A preliminary investigation of alternatives to fumagillin for the treatment of Loma salmonae in rainbow trout. J. Comp. Path., 121, p. 241-248
- SPSS 2004. Statistical and package for soci al science, SPSS for windows release14.0.0, 19, 2004."Standard version, copyright SPSS Inc., 1989 2004.

- Survarna SK, Layton C, Bancroft JD. 2013. Bancroft's Theory and Practice of Histological Techniques. 7thEdn., Churchill Livingstone, Elsevier.
- Taha RG. 2018. Sesonal Variations, Prevalence and intensity of helminth Parasites of some freashwater fish in Ismailia canal, Egypt. Journal of the Egyptian Society of Parasitology, 48(2):301-308.
- Vernon ET. 2006. Aquatic Biodiversity in Latin America, Amazon Fish Parasites, Volume 1
- Wabuke-Bnon infectedoti, M.A.N.,1980. The prevalence and pathology of the cestode Polyonchobothrium clarias (Woodland, 1925) in the teleost, Clarias mossambicus (Peters). J. Fish Dis., (3): 223–230.
- Wakenell PS. 2010. Haematology of chickens and turkeys. In: Weiss, D.J. and Wardrop (Veterinary haematology 6th ed. John Wiley& Sons. Ames, Iowa, USA., Pp.957– 967.
- Walaa Awadin Eman Zahran Viola H, Zaki. 2012. Impact of some prevalent parasitic diseases on pathological alterations in African (Clarias garpienus) in Dakahlia governorate, Egypt. The Global Journal of Fisheries and Aqua. Res. - Vol. 5 No. 5, (2012) - ISSN 18191Proc. of the 5th Global Fisheries & Aqua. Research Conf., Egypt, (2012)32. 16 pp. Zuskova E, Piackova V, Machova J, Chupani L, Steinbach, C, Stara, A, Velisek J. 2018. Efficacy and toxicity of praziquantel in helminth infected barbel (Barbus barbus L.). Journal of Fish Diseases, (41):643-649.